

CASE REPORT

Carcinosarcoma of Stomach with Chondroblastic Differentiation: A Rare Case and Review of Literature

Mazaher Ramezani¹, Maryam Mirzaie¹, Masoud Sadeghi^{2*}

¹Molecular Pathology Research Center, Emam Reza Hospital, Kermanshah University of Medical Sciences, Kermanshah, Iran

²Medical Biology Research Center, Kermanshah University of Medical Sciences, Kermanshah, Iran

ARTICLE INFO

Article History:

Received: 25.06.2017

Accepted: 29.08.2017

Keywords:

Carcinosarcoma

Stomach

Malignancy

Incidence

Pathology

*Corresponding author:

Masoud Sadeghi,
Medical Biology Research Center,
Kermanshah University of Medical
Sciences, Kermanshah, Iran
Email: sadeghi_mbrc@yahoo.com

ABSTRACT

Gastric carcinosarcoma is a rare cancer of adults with poor prognosis compared with other gastric malignancies. To the best of our knowledge, the present report is the first case of gastric carcinosarcoma with chondroblastic differentiation in Iran. A 63-year-old man with epigastric pain was admitted to the surgery department. Abdominopelvic CT-scan showed a hypodense mass lesion in distal gastric lesser curvature measuring 5.7 x 4.0 cm with decreased enhancement after contrast injection. Microscopic examination revealed coexistence of carcinomatous and sarcomatous components, presence of vascular and perineural invasion and involvement of the adjacent lymph nodes. This is a report of a rare case of gastric carcinosarcoma with chondroblastic differentiation.

Please cite this article as: Ramezani M, Mirzaie M, Sadeghi M. Carcinosarcoma of Stomach with Chondroblastic Differentiation: A Rare Case and Review of Literature. IJBC 2017; 9(4): 125-127.

Introduction

Carcinosarcoma of the stomach is a rare malignant biphasic neoplasm which both carcinomatous and sarcomatous components exist in the tumor.¹ The prognosis of gastric carcinosarcoma is poor compared with other gastric carcinomas.² Histological identification of the simultaneous carcinomatous and sarcomatous components as well as the immunohistochemical (IHC) analysis is critical for diagnosis of this neoplasm.³ Herein, we report the first case of gastric carcinosarcoma with chondroblastic differentiation in Iran.

Case Report

A 63-year-old man with intermittent epigastric pain of one year duration was admitted to the surgery department of Emam Reza Hospital, Kermanshah, Iran. The pain was more severe after meals without associated nausea or vomiting. His past medical history was positive for

cerebrovascular accident a few days ago. He was a heavy smoker for twenty years who had ceased smoking since 20 years ago. A complete imaging study with abdominopelvic scanning showed a hypodense mass lesion in distal gastric lesser curvature measuring 5.7×4.0 cm with decreased enhancement after contrast injection along with increased urinary bladder wall thickness and a diverticulum. The brain CT scan showed a hypodensity in posterior right parieto-occipital lobe with white matter involvement suggestive of subacute ischemic focus. The patient underwent total gastrectomy, jejunal reconstruction and splenic and hepatic lymphadenectomy for staging of the patient. Macroscopically, the specimen was measured 15×6×4 cm, contained an attached omentum measuring up to 10 cm. The cut section of the specimen revealed a gray mass in stomach measuring up to 10 cm (Figure 1). Hepatic and splenic retroperitoneal lymph nodes were submitted in different containers.

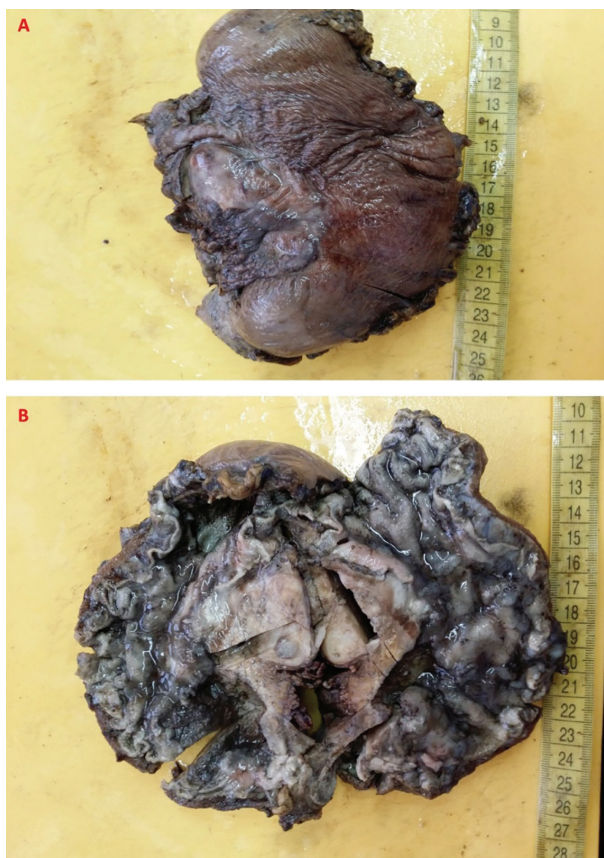

Figure 1: Gross specimen of stomach with tumor; (A) Outer aspect, (B) Inner aspect

Microscopic examination revealed carcinosarcoma (sarcomatoid carcinoma) components extending to serosa with equal carcinomatous (adenocarcinoma, moderately differentiated) and sarcomatous (Chondrosarcoma, high grade) components (Figure 2). There was also evidence of vascular and perineural invasion with lymph node involvement in 3 lymph nodes (Figure 3). Surgical margins were free of tumor. An informed consent was obtained from the patient to report the case.

Discussion

This is a report of a rare case of carcinosarcoma of the stomach in an Iranian man with intermittent epigastric pain. Fujiie and colleagus reported 60 cases of gastric carcinosarcoma from Japan.⁴ There are also reports on 28 patients with carcinomasarcoma of the stomach.⁵⁻⁷ Fujii has reported cases of gastric carcinosarcoma with rhabdomyosarcomatous differentiation.⁴ According to the literature, both sexes are reported equally. In addition, most patients have demonstrated lymph node involvement at diagnosis.^{1,3,8-11} A number of studies have shown that patients with carcinosarcoma had a history of epigastric pain about 2-12 months before diagnosis.^{1,3,6,9,12}

Carcinosarcoma is a rare malignancy with both sarcomatous and carcinomatous components together that the carcinomatous component usually consists of intestinal type adenocarcinoma and the sarcomatous component may present myoblastic, chondroblastic, lipid or osteoblastic differentiation.^{2,13} This case indicated adenocarcinoma in carcinomatous component

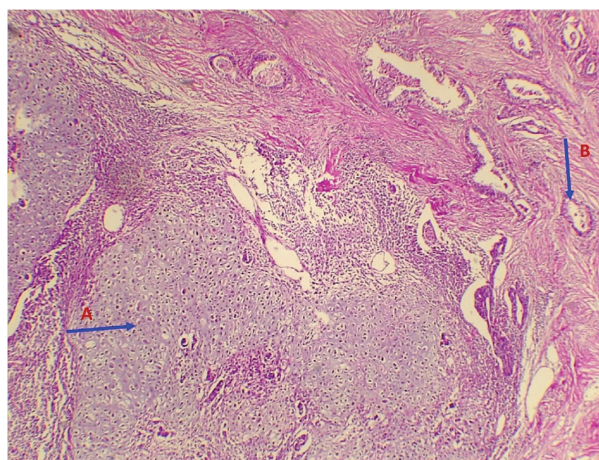

Figure 2: Carcinosarcoma of stomach (Hematoxyline and Eosin stain, $\times 40$); see arrows: (A) Sarcomatous component (B) Carcinomatous component

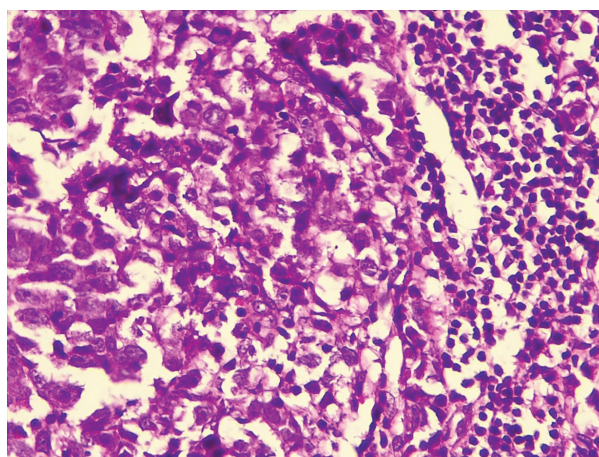

Figure 3: Lymph node involvement by gastric carcinosarcoma (Hematoxyline and Eosin stain, $\times 100$)

and chondrosarcoma in its sarcomatous component. It should be noted that due to the coexistence of the two components in the tumor, one should be careful not to miss the exact diagnosis. In one report, the primary diagnosis which was made through biopsy of the tumor was changed from poorly differentiated adenocarcinoma to carcinosarcoma with rhabdomyosarcomatous differentiation after resection of the tumor.¹⁴ This shows the importance of adequate sampling for definitive pathological diagnosis. It is noteworthy that cases of carcinosarcoma of esophagus has also been reported.¹⁵ Tsuneyama and co-workers reported a case of gastric carcinosarcoma with rhabdomyosarcomatous and neuroendocrinal differentiation with expression of chromogranin in IHC, presenting that the origin of cell types in this tumor may be more variable.¹⁶

Conclusion

This report described a rare case of gastric carcinosarcoma with chondroblastic differentiation. The most cases of gastric carcinosarcoma had a history of epigastric pain and displayed lymph node involvement. Adequate sampling of the specimen should be performed not to miss the particular diagnosis in large tumors.

Conflict of Interest: None declared.

References

1. Cirocchi R, Trastulli S, Desiderio J, Grassi V, Barillaro I, Santoro A, et al. Gastric carcinosarcoma: A case report and review of the literature. *Oncol Lett.* 2012;4(1):53-7. doi: 10.3892/ol.2012.699. PubMed Central PMCID: PMC3398362.
2. Teramachi K, Kanomata N, Hasebe T, Ishii G, Sugito M, Ochiai A. Carcinosarcoma (pure endocrine cell carcinoma with sarcoma components) of the stomach. *Pathol Int.* 2003;53(8):552-6. PubMed PMID: 12895235.
3. Choi KW, Lee WY, Hong SW, Chang YG, Lee B, Lee HK. Carcinosarcoma of the stomach: a case report. *J Gastric Cancer.* 2013;13(1):69-72. doi: 10.5230/jgc.2013.13.1.69. PubMed Central PMCID: PMC3627810.
4. Fujii M, Yamamoto M, Taguchi K, Iwanaga A, Ohgaki K, Egashira A, et al. Gastric carcinosarcoma with rhabdomyosarcomatous differentiation: a case report and review. *Surg Case Rep.* 2016;2(1):52. doi: 10.1186/s40792-016-0176-z. PubMed PMID: 27250580. PubMed Central PMCID: PMC4889528.
5. Tanimura H, Furuta M. Carcinosarcoma of the stomach. *Am J Surg.* 1967;113(5):702-9. PubMed PMID: 6021448.
6. Robey-Cafferty SS, Grignon DJ, Ro JY, Cleary KR, Ayala AG, Ordonez NG, et al. Sarcomatoid carcinoma of the stomach. A report of three cases with immunohistochemical and ultrastructural observations. *Cancer.* 1990;65(7):1601-6. PubMed PMID: 2178769.
7. Kayaselcuk F, Tuncer I, Toyganözü Y, Bal N, Özgür G. Carcinosarcoma of the stomach. *Pathol Oncol Res.* 2002;8(4):275-7. PubMed PMID: 12579216.
8. Selcukbiricik F, Tural D, Senel ET, Dervisoglu S, Serdengeci S. Gastric carcinoma with osteoblastic differentiation. *Int J Surg Case Rep.* 2012;3(11):516-9. doi: 10.1016/j.ijscr.2012.07.001. PubMed Central PMCID: PMC3437389.
9. Randjelovic T, Filipovic B, Babic D, Cemerikic V, Filipovic B. Carcinosarcoma of the stomach: a case report and review of the literature. *World J Gastroenterol.* 2007;13(41):5533-6. doi: 10.3748/wjg.v13.i41.5533. PubMed Central PMCID: PMC4171295.
10. Yoshida H, Tanaka N, Tochigi N, Suzuki Y. Rapidly deforming gastric carcinosarcoma with osteoblastic component: an autopsy case report. *World J Gastroenterol.* 2012;18(30):4064-8. doi: 10.3748/wjg.v18.i30.4064. PubMed PMID: 22912559.
11. Zhu CC, Li MR, Lin TL, Zhao G. Sarcomatoid carcinoma of the stomach: A case report and literature review. *Oncol Lett.* 2015;10(3):1385-9.
12. Cho KJ, Myong NH, Choi DW, Jang JJ. Carcinosarcoma of the stomach. A case report with light microscopic, immunohistochemical, and electron microscopic study. *APMIS.* 1990;98(11):991-5. PubMed PMID: 2248773.
13. Kuroda N, Oonishi K, Iwamura S, Ohara M, Hirouchi T, Mizumo K, et al. Gastric carcinosarcoma with neuroendocrine differentiation as and leiomyosarcomatous and myofibroblastic differentiation as the sarcomatous component. *APMIS.* 2006;114(3):234-8. doi: 10.1111/j.1600-0463.2006.apm_328.x. PubMed PMID: 16643190.
14. Omori H, Onuma H, Nio Y, Sato Y, Takubo K, Takeda H. A case report of gastric carcinosarcoma with rhabdomyosarcomatous differentiation. *Nihon Rinsho Geka Gakkai Zasshi (Journal of Japan Surgical Association).* 2007;68(1):76-80. doi: 10.3919/jjsa.68.76.
15. Xu F, Zou WB, Li XP, Xu YM, Qi XF, Hu LH, et al. Multiple carcinosarcomas of the esophagus and stomach. *Oncol Lett.* 2013;5(3):1017-21. doi: 10.3892/ol.2012.1095. PubMed Central PMCID: PMC3576283.
16. Tsuneyama K, Sasaki M, Sabit A, Yokoi K, Arano Y, Imai T, et al. A case report of gastric carcinosarcoma with rhabdomyosarcomatous and neuroendocrinal differentiation. *Pathol Res Pract.* 1999;195(2):93-7;discussion 98. doi: 10.1016/S0344-0338(99)80077-6. PubMed PMID: 10093828.